



Case Study: Skin Graft



- Female with deep ulcer on right foot
- Patient has already had partial amputation of left foot from similar condition
- Patient received a split thickness skin graft
- CDO applied at 10 ml/hr for 9 days with two-part absorbent foam layer and occlusive dressing to ensure take of graft
- Graft continued to full closure

Day 0 – Start of Treatment, Deep Pressure Ulcer



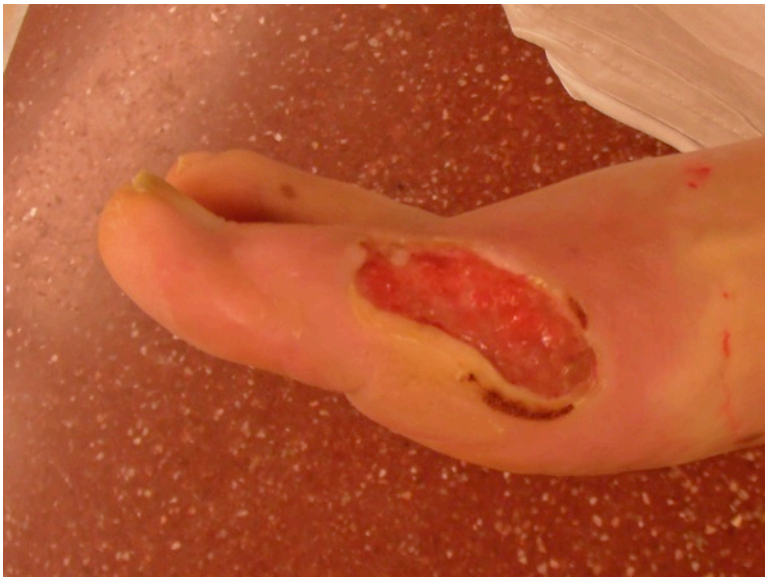

Day 14 – Split Thickness Graft Healing



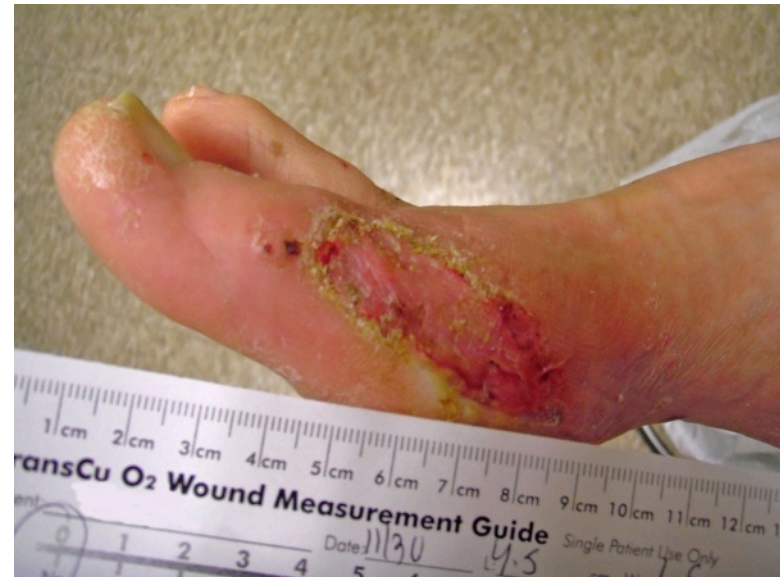

(091109ER - Courtesy of Dr. S. Nicholas Desai, DPM, FACFAS, Chief, Department of Surgery, Memorial Hermann Sugar Land, Texas)