



Case Study: Pressure Ulcer



- 50 year old Caucasian female with a pressure ulcer, open for 90 days, ulcer has progressively gotten larger, deeper, more malodorous, fibrotic, and necrotic
- Comorbidities: diabetes, diabetic retinopathy & peripheral neuropathy...
- Previous therapies include: multiple debridements, local wound care with various wound care products, and an attempt at primary closure
- Full closure achieved with CDO by 55 days



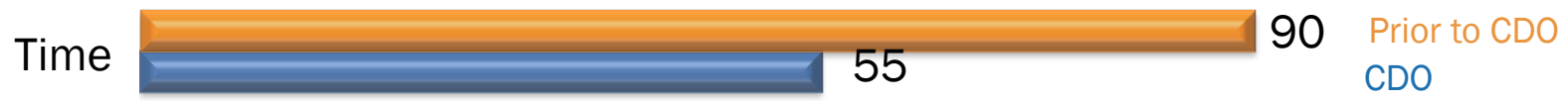

Day 0 – Initiation of CDO



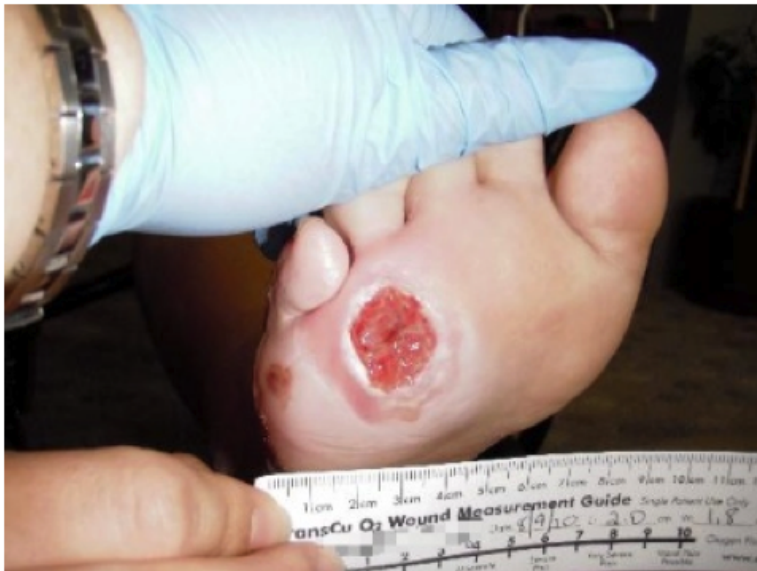

Day 55 – Full Closure of Wound



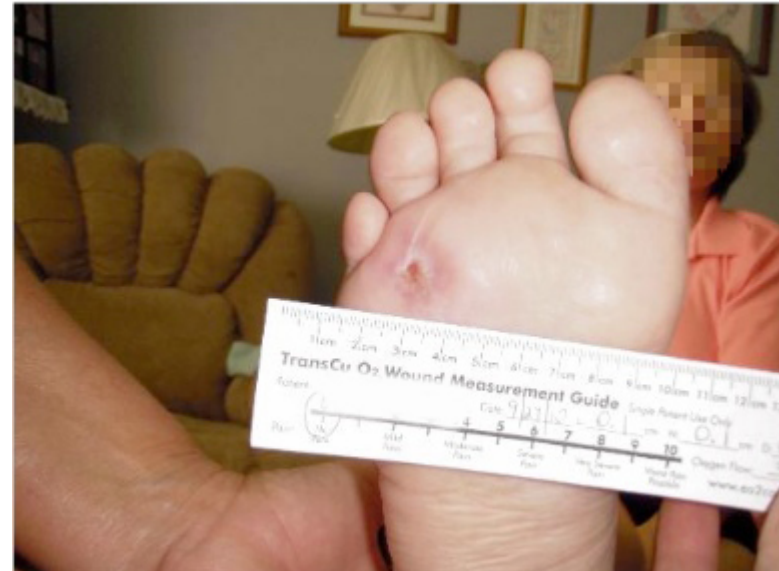

(100809WP - Pictures courtesy of Dr. Christine Salcher, DPM, Sherman, Texas and Amyee McAlister, Healthline)