



# Case Study: Diabetic Foot Ulcer



- 61 year old Caucasian male with a diabetic ulcer on the left ankle for over 45 days
- Comorbidities: chronic obstructive pulmonary disease, diabetes
- Previous therapies include: conventional wound care interventions
- Full closure achieved with CDO at 3 ml/hr by 98 days

Day 0 - Initiation of CDO, mild pain



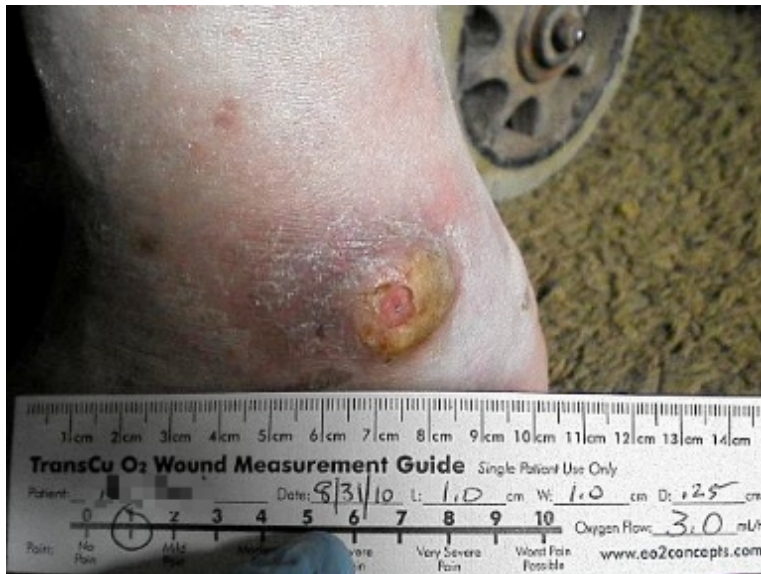

Day 57 - Healthy healing wound, no pain



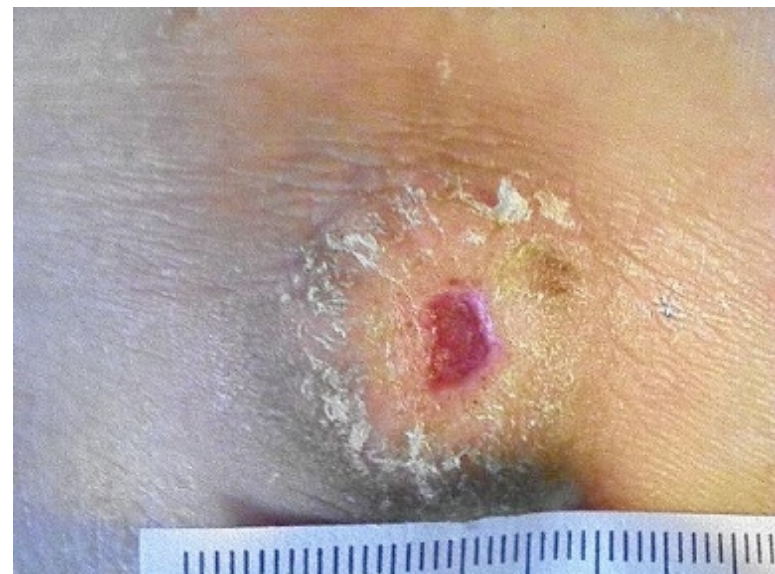

(100831AB - Pictures courtesy of Jill Pridgen, Physician Assistant - Certified)